

Focus on head and neck cancer

Li Mao,* Waun K. Hong, and Vassiliki A. Papadimitrakopoulou

Department of Thoracic/Head and Neck Medical Oncology, The University of Texas M.D. Anderson Cancer Center, Program in Cancer Biology, The University of Texas Graduate School of Biomedical Sciences at Houston, Houston, Texas 77030

*Correspondence: lmao@mdanderson.org

Introduction

Head and neck squamous cell carcinoma (HNSCC) is one of the most common types of human cancer, with an annual incidence of more than 500,000 cases worldwide. In the United States alone, approximately 28,000 men and 12,000 women are diagnosed with HNSCC each year, representing 3.2% of all newly diagnosed cancers; the disease also accounts for 2.1% of cancer-related deaths in the United States (Jemal et al., 2004). HNSCC is associated with severe disease- and treatment-related morbidity and has a 5-year survival rate of approximately 50%; this rate has not improved in more than 2 decades (Forastiere et al., 2001).

HNSCC is a complex disease arising in various organs, including the oral cavity, pharynx, and larynx. Tumors from these different sites have distinct clinical presentations and clinical outcomes, and are treated with different strategies, which may include surgery, radiotherapy, and chemotherapy. Recent molecular studies have advanced our understanding of the disease and provided a rationale to develop novel strategies for its early detection, classification, prevention, and treatment.

Tobacco use and alcohol intake are the major risk factors for development of HNSCC (Decker and Goldstein, 1982). However, the exact mechanisms by which tobacco carcinogens and alcohol induce transformation and malignant progression of epithelial cells in the head and neck are not fully understood. The fact that most tobacco and alcohol users do not develop HNSCC in their lifetimes and that approximately 20% of patients with HNSCC, particularly female and those with younger ages, have no clear evidence of exposure to the common risk factors underscores the complexity of HNSCC tumorigenesis and the important role of gene-environment interactions in the tumorigenic process.

Like most epithelial cancers, HNSCC develops through the accumulation of multiple genetic and epigenetic alterations in a multistep process (Figure 1). Deletion of tumor suppressor regions, mutations and de novo promoter methylation of tumor suppressor genes, and amplification or overexpression of oncogenes have been frequently detected in HNSCC. Many of these alterations occur early in tumorigenesis and are identified in premalignant lesions of the head and neck—and even in histologically normal tissues—that are chronically exposed to common carcinogens. Further understanding of the molecular process behind HNSCC tumorigenesis will be essential for the development of novel strategies for early diagnosis and cancer risk assessment, molecular classification, and targeted prevention and treatment (Figure 1).

Etiology

Through a large number of epidemiologic studies, a strong link has been established between the use of tobacco and an increased risk for HNSCC. Alcohol is another independent risk factor for the disease that may have a synergistic effect when

combined with tobacco. The risk for development of oral cancer is 3 to 9 times greater in those who smoke or drink and as much as 100 times greater in those who both smoke and drink heavily than in those who neither smoke nor drink (Neville and Day, 2002). Mutations of *p53* have been found more frequently in the HNSCC of smokers and drinkers than in those of other patients (Brennan et al., 1995), suggesting that inactivation of the *p53* tumor suppressor gene is important in tobacco- (and possibly alcohol-) induced HNSCC tumorigenesis.

Human papillomavirus (HPV) may play an important role in the etiology of HNSCC, particularly for tumors of the oropharynx (Gillison et al., 2000). The E6 protein found in the oncogenic high-risk types of HPV, such as HPV-16, can bind to the *p53* protein and accelerate its degradation, thereby limiting its ability to inhibit growth of, induce apoptosis in, or cause substantial genetic damage to cancer cells. Thus, it is not surprising that HNSCC with *p53* mutations rarely carry HPV, while oropharyngeal tumors with E6-protein expression lack *p53* mutations (Gillison et al., 2000; Mork et al., 2001), supporting the role of HPV in the development of a subset of HNSCC.

Other risk factors for HNSCC include poor hygiene in the oral cavity; environmental contaminants such as paint fumes, plastic byproducts, and gasoline fumes; gastroesophageal reflux disease; dietary factors; and use of marijuana. In patients with HNSCC who lack clear exposure to the common risk factors, the identification of the etiology of HNSCC will be critical to develop strategies to prevent and treat the disease.

Histologic and clinical classification

HNSCC is graded histologically as well, moderately, or poorly differentiated carcinoma. Well-differentiated tumors contain orderly stratification and heavy keratinization in a pear formation. Moderately differentiated tumors have prickly cells, some stratification, and less keratinization. Poorly differentiated tumors are still recognizable as squamous cell carcinomas but manifest prominent nuclear pleomorphisms and atypical mitosis. However, although the histologic differentiation status is required in pathology reports of HNSCC, it provides limited information to guide treatment decisions because a strong association between differentiation status and clinical outcome or treatment response is lacking.

The anatomic location of HNSCC is important for their clinical classification because tumors arising from different locations often have distinct clinical outcomes and different functional considerations. For example, tumors in the hypopharynx have a higher probability of metastasizing compared to tumors in the oral cavity or larynx. By contrast, laryngeal tumors metastasize infrequently, and patients with these tumors often receive no or minimal surgery but do receive chemoradiotherapy in order to retain their speech function (Forastiere et al., 2003).

The TNM staging system is important in clinical practice to guide treatment selection, and survival of HNSCC patients is

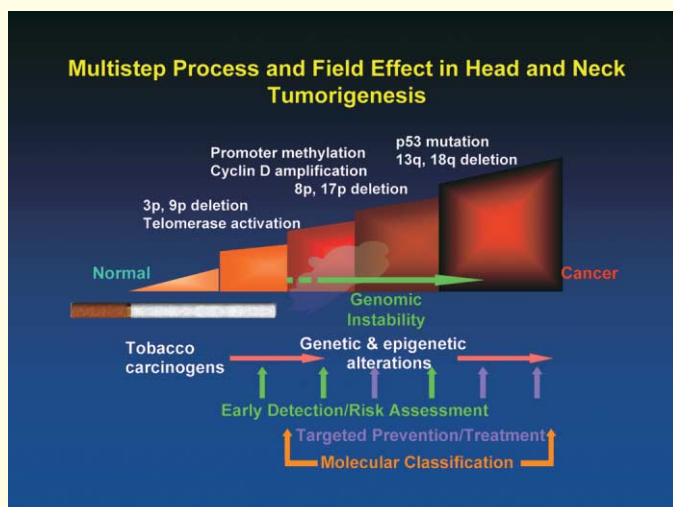

Figure 1. Multistep process and field effect in HNSCC tumorigenesis

Chronic exposure to tobacco carcinogens in the upper aerodigestive tract causes genetic and epigenetic damage in epithelial cells. Accumulation of this damage leads to the development of premalignant lesions and invasive cancers. Understanding the common genetic and epigenetic alterations that are important in the tumorigenic process is critical in the development of molecularly based management strategies.

strongly associated with TNM stage. The system is based on tumor size and invasion features (T stage), regional lymph node spread (N stage), and the presence of distant metastasis (M stage). However, patients classified as having the same stage of disease may differ substantially in their response to the same treatment and in their clinical outcome, indicating the need for a staging system based on molecular characteristics of the tumors.

Molecular basis of HNSCC tumorigenesis

Deletion of one of the two alleles at chromosomes 3p (multiple regions) and 9p21 is the most frequent event in lesions of the head and neck with only mild histologic changes, such as hyperplasia and mild dysplasia, and even in some normal-appearing epithelial cells (Mao et al., 1996a). Because these chromosomal regions harbor tumor suppressor genes, such as *FHIT* at 3p14 and *p16^{INK4a}* at 9p21, such deletions might affect malignant transformation. This theory is supported by the observation that the lesions of oral leukoplakia with deletions at 3p14 and 9p21 carry a higher risk for transformation into invasive tumors (Mao et al., 1996a; Rosin et al., 2000). Oral leukoplakia is the most common head and neck premalignant lesion and has a malignant transformation rate as high as 24% (Papadimitrakopoulou et al., 1997). However, our ability to predict the malignant potential of these lesions based on pathologic findings is very limited. Given the identification of multiple molecular alterations in these lesions, molecular markers may have promise in improving our ability to determine the true cancer risk of these lesions. Another important event in the early tumorigenic process of HNSCC is the reactivation of telomerase (Mao et al., 1996b; Mutirangura et al., 1996) prolonging survival of cells with genetic abnormalities and making accumulation of multiple genetic alterations possible. Califano et al. analyzed head and neck lesions at various stages of tumorigenesis to detect deletions at multiple chromosomal regions and proposed a progression model (Califano et al., 1996).

The *p53* tumor suppressor gene is the most frequently mutated gene in HNSCC, with a frequency close to 50% (Brennan et al., 1995). Inactivation of *p53* makes HNSCC more resistant to radiotherapy and oral premalignancies less sensitive to retinoid-based chemopreventive strategies (Koch et al., 1996; Shin et al., 2000). Gene amplification and protein overexpression have been found in HNSCC. The gene *cyclin D1*, for example, is frequently amplified and overexpressed in early stage head and neck tumorigenesis (Izzo et al., 2003). Overexpression of epidermal growth factor receptor (EGFR) is an important feature in HNSCC and has been the basis for targeting EGFR as a treatment strategy (Pomerantz and Grandis, 2003). *p63*, a *p53* homolog with oncogenic property, is also frequently amplified and overexpressed in HNSCC (Patturajan et al., 2002).

Silencing gene expression by hypermethylation of CpG-rich promoters is a common mechanism to inactivate tumor suppressor genes in many types of cancers, such as *p16*, *DAP-kinase*, and *E-cadherin* in HNSCC (Herman and Baylin, 2003; Hasegawa et al., 2002). Aberrant pre-mRNA splicing is another epigenetic mechanism that may inactivate tumor suppressor genes and generate oncogenes (Bartel et al., 2002). We have shown that this may be an important mechanism to inactivate *FHIT* in HNSCC (Mao et al., 1996c).

Many of these molecular abnormalities, particularly DNA deletions and amplifications, are the consequence of genomic instability. Recent studies have shown that genomic instability (aneuploidy) is critical in oral cancer development (Sudbo et al., 2001) and that patients whose tumors developed from aneuploidy lesions had extremely poor clinical outcomes (Sudbo et al., 2004). Understanding the mechanism for genomic instability may lead to novel preventive or therapeutic strategies preventing or minimizing genomic instability.

Field cancerization and development of multiple tumors

The concept of field cancerization was introduced to explain how multiple primary tumors develop in the upper aerodigestive tract, based on the fact that the entire tract is chronically exposed to common carcinogens, such as tobacco smoke (Slaughter et al., 1953). The concept has been challenged because some clinically diagnosed second primary tumors distant from the original tumor appeared to derive from clonal spreading of the original one based on genetic analysis (Bedi et al., 1996). In a recent study, we showed that clonal spreading occurred in invasive and noninvasive lesions, although the probability of clonal spreading increased with tumor progression. However, we also found that other multiple oral lesions developed independently, supporting a strong role for field cancerization (Jang et al., 2001). Figure 2 shows the location of a patient's multiple oral lesions that developed over a 10-year period to illustrate the effect of carcinogen-induced field cancerization and clonal spreading based on molecular analysis.

Prevention

The development of HNSCC requires accumulation of genetic and epigenetic alterations, and thus can theoretically be interrupted, delayed, or reversed through the use of natural or synthetic agents in a process known as chemoprevention (Hong and Sporn, 1997).

High-dose retinoids have established efficacy in the reversal of early oral premalignant lesions but are associated with mucocutaneous toxicity (Hong et al., 1986). The efficacy of

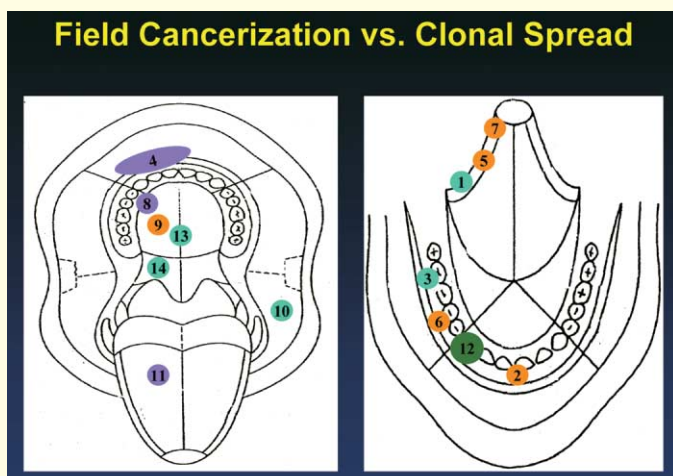

Figure 2. Field cancerization versus clonal spread

The diagram shows the sites of 14 oral lesions that developed in a patient over 10 years. There were nine invasive cancers and five premalignant lesions. Each lesion was treated by complete resection at the time of diagnosis. Each lesion is numbered according to the sequence of diagnosis. Lesions with the same color shared identical genetic alterations, suggesting the same clonal origin based on results of genetic analysis and a mathematical model. Four independent clones might have been responsible for the development of all 14 oral lesions in this patient.

retinoids on moderately and severely dysplastic lesions were addressed with a combination of interferon- α , α -tocopherol, and 13-*cis*-retinoic acid (Papadimitrakopoulou et al., 1999). The study revealed the activity of this combination in reversing histology of laryngeal lesions but with persistence of genetic abnormalities in the tissue despite histologic response (Mao et al., 1998). A phase II trial showed that the same combination of drugs was highly effective as bioadjuvant therapy in patients previously treated for a locally advanced head and neck cancer (Shin et al., 2001).

The possibility of preventing second primary tumors was suggested by a randomized, double-blinded, placebo-controlled trial of high-dose 13-*cis*-retinoic acid taken for 1 year by patients whose original HNSCC were curatively treated (Hong et al., 1990). However, these results were not confirmed by studies with low-dose 13-*cis*-retinoic acid (Khuri et al., 2003) or with different retinoids (van Zandwijk et al., 2000).

New strategies in chemoprevention include targeting *p53* abnormalities, selective cyclooxygenase-2 inhibitors, EGFR kinase inhibitors, and the epigallocatechin gallate component of green tea. Newer studies should be designed to treat lesions with a higher genetically defined risk for cancer development, such as aneuploidy or loss of heterozygosity at specific tumor suppressor loci in oral premalignant lesions (Sudbo et al., 2001; Mao et al., 1996b; Partridge et al., 2000; Rosin et al., 2000) or patients with certain *cyclin D1* polymorphisms (Izzo et al., 2003).

Current treatment of head and neck cancer

Advances have occurred in all major treatments for HNSCC, including surgery, radiotherapy, chemotherapy, and use of targeted therapeutic agents. The focus of surgical innovation during the past decade has been the conservation of organ function and more effective means of reconstruction. Advances in radiotherapy approaches have involved dividing the dose of radiotherapy to increase its efficacy, including hyperfractiona-

tion and accelerated fractionation. Phase III trials testing both of these approaches have documented that they result in a 10% to 15% improvement in local and regional tumor control in patients with middle-stage to advanced-stage disease, although without a significant change in the overall survival rate (Fu et al., 2000; Horiot et al., 1997).

In the past several years, new treatment strategies have incorporated chemotherapy as an integral component of potentially curative therapy aimed at organ preservation, optimal disease control, and prolongation of survival time.

In the late 1980s to mid-1990s, induction chemotherapy followed by radiotherapy achieved the goal of laryngeal preservation, as demonstrated by the Veterans Administration Laryngeal Cancer Study and the similarly designed trial of the European Organization for Research and Treatment of Cancer, for hypopharyngeal cancer, with equivalent survival for patients treated with induction chemotherapy followed by radiotherapy to that of patients treated with standard surgical resection followed by postoperative radiation (Department of Veterans Affairs Laryngeal Cancer Study Group, 1991; Lefebvre et al., 1996).

Over the past 10 years, the simultaneous administration of chemotherapy and radiotherapy has become the subject of intense clinical research. The rationale for this approach lies in its potential to overcome radioresistance within the irradiated field, to eradicate micrometastatic disease, to target different cell subpopulations within the tumor, to enable chemotherapy-associated inhibition of repair of DNA damage induced by radiation, and to cause cell cycle redistribution toward more radiosensitive phases.

A meta-analysis that included 63 randomized studies conducted between 1965 and 1993 showed an absolute survival benefit of 4% at 5 years with the addition of chemotherapy to locoregional treatment. The survival benefit was confined to trials that compared concomitant chemoradiotherapy with radiotherapy alone (absolute survival benefit for chemoradiotherapy, 8% at 5 years) (Pignon et al., 2000). Recent phase III studies have almost uniformly supported the superiority of concurrent chemoradiotherapy over radiation alone in the setting of unresectable HNSCC (Forastiere et al., 2001), in terms of either survival (Adelstein et al., 2003; Jeremic et al., 2000) or organ preservation (Forastiere et al., 2003).

The potential advantages of using multiagent chemoradiotherapy have been investigated in several phase II or III trials. Satisfactory results have been reported in phase II trials with the combination of radiation, 5-fluorouracil, and hydroxyurea (Kies et al., 2001; Vokes et al., 2000). A recent phase II randomized study was conducted by the Radiation Therapy Oncology Group (RTOG 9703) to compare three doublet chemotherapy regimens (cisplatin and 5-fluorouracil, hydroxyurea and 5-fluorouracil, and cisplatin and paclitaxel) administered with conventional radiotherapy (Garden et al., 2001). Although no statistically significant difference in survival rate was shown among three arms, all had superior survival rates compared with historical radiation-alone data from the RTOG. Further randomized studies are needed to establish the optimal combination regimen for chemoradiotherapy programs.

Based on these data, the standard nonsurgical therapy for patients with HNSCC should involve combined radiation and chemotherapy, given concurrently. The optimal chemotherapy regimen and fractionation scheme and the role of induction and adjuvant chemotherapy still remain to be defined.

Given the locoregional pattern of treatment failure in

cate in and cause lysis of cells deficient in *p53* tumor suppressor activity have been developed. Phase I and II clinical trials of the intralesional injection of ONYX-015 in patients with recurrent or refractory HNSCC suggest that the adenovirus is effective and that the responses at injected tumor sites are durable (Khuri et al., 2000). Replacement of the *p53* gene using an adenovirus containing the wild-type *p53* gene (Ad-*p53* or RPR-INGN-201) has been evaluated in a phase I trial in patients with advanced, recurrent HNSCC and has led to some durable responses and to a pathologic complete response (Clayman et al., 1998). Based on these promising initial data, two ongoing trials are testing the combination of Ad-*p53*, cisplatin, and 5-fluorouracil versus cisplatin and 5-fluorouracil alone and testing Ad-*p53* versus methotrexate as a second-line therapy in patients with recurrent or metastatic HNSCC.

Some additional targets worthy of exploration in HNSCC for which either small molecules or antibodies are in clinical development are the mTOR inhibitors, insulin-like growth factor-signaling blockers, histone deacetylase inhibitors, and heat shock protein 90 inhibitors.

Conclusions

Progress in treatment of HNSCC has been slow and challenging. However, a number of studies have established the feasibility and efficacy of combining treatment modalities to enable organ preservation and have laid the framework for circumvention of the treatment plateau encountered with conventional cytotoxic agents through the integration of molecularly targeted agents. The challenges that lie ahead include determining the optimal dose and sequence of these agents, the choice of the appropriate setting for using biologically active agents targeting actions different pathways of tumor growth, and, most important, the timely integration of laboratory-based studies and molecular imaging into the development of new treatments.

Acknowledgments

Supported in part by NCI grants CA 79437, CA86390, and CA79007.

References

- Adelstein, D.J., Li, Y., Adams, G.L., Wagner, H., Jr., Kish, J.A., Ensley, J.F., Schuller, D.E., and Forastiere, A.A. (2003). An intergroup phase III comparison of standard radiation therapy and two schedules of concurrent chemoradiotherapy in patients with unresectable squamous cell head and neck cancer. *J. Clin. Oncol.* **21**, 92–98.
- Bartel, F., Taubert, H., and Harris, L.C. (2002). Alternative and aberrant splicing of MDM2 mRNA in human cancer. *Cancer Cell* **2**, 9–15.
- Bedi, G., Westra, W., Gabrielson, E., Koch, W., and Sidransky, D. (1996). Multiple head and neck tumors: evidence for a common clonal origin. *Cancer Res.* **56**, 2484–2487.
- Brennan, J., Boyle, J., Koch, W., Goodman, S., Hruban, R., Eby, Y., Couch, M., Forastiere, A., and Sidransky, D. (1995). Association between cigarette smoking and mutation of the *p53* gene in head and neck squamous carcinoma. *N. Engl. J. Med.* **332**, 712–717.
- Califano, J., van der Riet, P., Westra, W., Nawroz, H., Clayman, G., Piantadosi, S., Corio, R., Lee, D., Greenberg, B., Koch, W., and Sidransky, D. (1996). Genetic progression model for head and neck cancer: implications for field cancerization. *Cancer Res.* **56**, 2488–2492.
- Clayman, G.L., el-Naggar, A.K., Lippman, S.M., Henderson, Y.C., Frederick, M., Merritt, J.A., Zumstein, L.A., Timmons, T.M., Liu, T.J., Ginsberg, L., et al. (1998). Adenovirus-mediated *p53* gene transfer in patients with advanced recurrent head and neck squamous cell carcinoma. *J. Clin. Oncol.* **16**, 2221–2232.
- Cohen, E.E., Rosen, F., Stadler, W.M., Recant, W., Stenson, K., Huo, D., and Vokes, E.E. (2003). Phase II trial of ZD1839 in recurrent or metastatic squamous cell carcinoma of the head and neck. *J. Clin. Oncol.* **21**, 1980–1987.
- De Crevoisier, R., Dometge, C., Wibault, P., Koscielny, S., Lusinchi, A., Janot, F., Bobin, S., Lubinski, B., Eschwege, F., and Bourhis, J. (2001). Full dose reirradiation combined with chemotherapy after salvage surgery in head and neck carcinoma. *Cancer* **91**, 2071–2076.
- Decker, J., and Goldstein, J.C. (1982). Risk factors in head and neck cancer. *N. Engl. J. Med.* **306**, 1151–1155.
- Department of Veterans Affairs Laryngeal Cancer Study Group. (1991). Induction chemotherapy plus radiation compared with surgery plus radiation in patients with advanced laryngeal cancer. *N. Engl. J. Med.* **324**, 1685–1690.
- Forastiere, A., Koch, W., Trotti, A., and Sidransky, D. (2001). Head and neck cancer. *N. Engl. J. Med.* **345**, 1890–1900.
- Forastiere, A.A., Goepfert, H., Maor, M., Pajak, T.F., Weber, R., Morrison, W., Glisson, B., Trotti, A., Ridge, J.A., Chao, C., et al. (2003). Concurrent chemotherapy and radiotherapy for organ preservation in advanced laryngeal cancer. *N. Engl. J. Med.* **349**, 2091–2098.
- Fu, K.K., Pajak, T.F., Trotti, A., Jones, C.U., Spencer, S.A., Phillips, T.L., Garden, A.S., Ridge, J.A., Cooper, J.S., and Ang, K.K. (2000). A Radiation Therapy Oncology Group (RTOG) phase III randomized study to compare hyperfractionation and two variants of accelerated fractionation to standard fractionation radiotherapy for head and neck squamous cell carcinomas: first report of RTOG 9003. *Int. J. Radiat. Oncol. Biol. Phys.* **48**, 7–16.
- Garden, A., Pajak, T., Vokes, E., Forastiere, A., Ridge, J., Jones, C., Horwitz, E., Glisson, B., Nabell, L., Cooper, J., et al. (2001). A phase II randomized trial of concurrent radiation (RT) and chemotherapy for advanced squamous cell carcinomas (SCC) of the head and neck: preliminary survival and toxicity outcomes. *Lung Cancer* **34**, S66–S67.
- Gillison, M.L., Koch, W.M., Capone, R.B., Spafford, M., Westra, W.H., Wu, L., Zahurak, M.L., Daniel, R.W., Viglione, M., Symer, D.E., et al. (2000). Evidence for a causal association between human papillomavirus and a subset of head and neck cancers. *J. Natl. Cancer Inst.* **92**, 709–720.
- Grandis, J.R., Melhem, M.F., Gooding, W.E., Day, R., Holst, V.A., Wagener, M.M., Drenning, S.D., and Tweardy, D.J. (1998). Levels of TGF- α and EGFR protein in head and neck squamous cell carcinoma and patient survival. *J. Natl. Cancer Inst.* **90**, 824–832.
- Hasegawa, M., Nelson, H.H., Peters, E., Ringstrom, E., Posner, M., and Kelsey, K.T. (2002). Patterns of gene promoter methylation in squamous cell cancer of the head and neck. *Oncogene* **21**, 4231–4236.
- Herman, J.G., and Baylin, S.B. (2003). Gene silencing in cancer in association with promoter hypermethylation. *N. Engl. J. Med.* **349**, 2042–2054.
- Hong, W.K., and Sporn, M.B. (1997). Recent advances in chemoprevention of cancer. *Science* **278**, 1073–1077.
- Hong, W.K., Endicott, J., Itri, L.M., Doos, W., Batsakis, J.G., Bell, R., Fofonoff, S., Byers, R., Atkinson, E.N., Vaughan, C., et al. (1986). 13-cis-retinoic acid in the treatment of oral leukoplakia. *N. Engl. J. Med.* **315**, 1501–1505.
- Hong, W.K., Lippman, S.M., Itri, L.M., Karp, D.D., Lee, J.S., Byers, R.M., Schantz, S.P., Kramer, A.M., Lotan, R., Peters, L.J., et al. (1990). Prevention of second primary tumors with isotretinoin in squamous-cell carcinoma of the head and neck. *N. Engl. J. Med.* **323**, 795–801.
- Horiot, J.C., Bontemps, P., van den Bogaert, W., Le Fur, R., van den Weijngaert, D., Bolla, M., Bernier, J., Lusinchi, A., Stuschke, M., Lopez-Torrecilla, J., et al. (1997). Accelerated fractionation (AF) compared to conventional fractionation (CF) improves loco-regional control in the radiotherapy of advanced head and neck cancers: results of the EORTC 22851 randomized trial. *Radiother. Oncol.* **44**, 111–121.
- Izzo, J.G., Papadimitrakopoulou, V.A., Liu, D.D., den Hollander, P.L., Babenko, I.M., Keck, J., El-Naggar, A.K., Shin, D.M., Lee, J.J., Hong, W.K., and Hittelman, W.N. (2003). Cyclin D1 genotype, response to biochemoprevention, and progression rate to upper aerodigestive tract cancer. *J. Natl. Cancer Inst.* **95**, 198–205.
- Jang, S.J., Chiba, I., Hirai, A., Hong, W.K., and Mao, L. (2001). Multiple oral squamous epithelial lesions: are they genetically related? *Oncogene* **20**, 2235–2242.

- Jemal, A., Tiwari, R.C., Murray, T., Ghafoor, A., Samuels, A., Ward, E., Feuer, E.J., and Thun, M.J. (2004). Cancer statistics, 2004. *CA Cancer J. Clin.* 54, 8–29.
- Jeremic, B., Shibamoto, Y., Milicic, B., Nikolic, N., Dagovic, A., Aleksandrovic, J., Vaskovic, Z., and Tadic, L. (2000). Hyperfractionated radiation therapy with or without concurrent low-dose daily cisplatin in locally advanced squamous cell carcinoma of the head and neck: a prospective randomized trial. *J. Clin. Oncol.* 18, 1458–1464.
- Khuri, F.R., Nemunaitis, J., Ganly, I., Arseneau, J., Tannock, I.F., Romel, L., Gore, M., Ironside, J., MacDougall, R.H., Heise, C., et al. (2000). A controlled trial of intratumoral ONYX-015, a selectively-replicating adenovirus, in combination with cisplatin and 5-fluorouracil in patients with recurrent head and neck cancer. *Nat. Med.* 6, 879–885.
- Khuri, F., Lee, J.J., Lippman, S.M., Kim, E.S., Cooper, J.S., Benner, S.E., Vokes, E.E., Pajak, T.F., Goepfert, H., and Hong, W.K. (2003). Isotretinoin effects on head and neck cancer recurrence and second primary tumors. *Proc. Am. Soc. Clin. Oncol.* 22, 90.
- Kies, M.S., Haraf, D.J., Rosen, F., Stenson, K., List, M., Brockstein, B., Chung, T., Mittal, B.B., Pelzer, H., Portugal, L., et al. (2001). Concomitant infusional paclitaxel and fluorouracil, oral hydroxyurea, and hyperfractionated radiation for locally advanced squamous head and neck cancer. *J. Clin. Oncol.* 19, 1961–1969.
- Koch, W., Brennan, J., Zahurak, M., Goodman, S., Westra, W., Schwab, D., Yoo, G., Lee, D., Forastiere, A., and Sidransky, D. (1996). p53 mutation and locoregional treatment failure in head and neck squamous carcinoma. *J. Natl. Cancer Inst.* 88, 1580–1586.
- Lebowitz, P.F., Davide, J.P., and Prendergast, G.C. (1995). Evidence that farnesyltransferase inhibitors suppress Ras transformation by interfering with Rho activity. *Mol. Cell. Biol.* 15, 6613–6622.
- Lefebvre, J.L., Chevalier, D., Lubinski, B., Kirkpatrick, A., Collette, L., and Sahmoud, T. (1996). Larynx preservation in pyriform sinus cancer: preliminary results of a European Organization for Research and Treatment of Cancer phase III trial. EORTC Head and Neck Cancer Cooperative Group. *J. Natl. Cancer Inst.* 88, 890–899.
- Mao, L., Lee, J., Fan, Y., Ro, J., Batsakis, J., Lippman, S., Hittelman, W., and Hong, W. (1996a). Frequent microsatellite alterations at chromosomes 9p21 and 3p14 in oral premalignancies. *Nat. Med.* 2, 682–685.
- Mao, L., El-Naggar, A.K., Fan, Y.H., Lee, J.S., Lippman, S.M., Kayser, S., Lotan, R., and Hong, W.K. (1996b). Telomerase activity in head and neck squamous cell carcinoma and adjacent tissues. *Cancer Res.* 56, 5600–5604.
- Mao, L., Fan, Y.H., Lotan, R., and Hong, W.K. (1996c). Frequent abnormalities of FHIT, a candidate tumor suppressor gene, in head and neck cancer cell lines. *Cancer Res.* 56, 5128–5131.
- Mao, L., El-Naggar, A.K., Papadimitrakopoulou, V., Shin, D.M., Shin, H.C., Fan, Y., Zhou, X., Clayman, G., Lee, J.J., Lee, J.S., et al. (1998). Phenotype and genotype of advanced premalignant head and neck lesions after chemopreventive therapy. *J. Natl. Cancer Inst.* 90, 1545–1551.
- Mendelsohn, J., and Baselga, J. (2003). Status of epidermal growth factor receptor antagonists in the biology and treatment of cancer. *J. Clin. Oncol.* 21, 2787–2799.
- Mork, J., Lie, A.K., Glatte, E., Hallmans, G., Jellum, E., Koskela, P., Moller, B., Pukkala, E., Schiller, J.T., Youngman, L., et al. (2001). Human papillomavirus infection as a risk factor for squamous-cell carcinoma of the head and neck. *N. Engl. J. Med.* 344, 1125–1131.
- Mutirangura, A., Supiyaphun, P., Tirekapan, S., Sriuranpong, V., Sakuntabhai, A., Yenrudi, S., and Voravud, N. (1996). Telomerase activity in oral leukoplakia and head and neck squamous cell carcinoma. *Cancer Res.* 56, 3530–3533.
- Neville, B.W., and Day, T.A. (2002). Oral cancer and precancerous lesions. *CA Cancer J. Clin.* 52, 195–215.
- Papadimitrakopoulou, V.A., Hong, W.K., Lee, J.S., Martin, J.W., Lee, J.J., Batsakis, J.G., and Lippman, S.M. (1997). Low-dose isotretinoin versus beta-carotene to prevent oral carcinogenesis: long-term follow-up. *J. Natl. Cancer Inst.* 89, 257–258.
- Papadimitrakopoulou, V.A., Clayman, G.L., Shin, D.M., Myers, J.N., Gillenwater, A.M., Goepfert, H., El-Naggar, A.K., Lewin, J.S., Lippman, S.M., and Hong, W.K. (1999). Biochemoprevention for dysplastic lesions of the upper aerodigestive tract. *Arch. Otolaryngol. Head Neck Surg.* 125, 1083–1089.
- Partridge, M., Pateromichelakis, S., Phillips, E., Emilion, G.G., A'Hern, R.P., and Langdon, J.D. (2000). A case-control study confirms that microsatellite assay can identify patients at risk of developing oral squamous cell carcinoma within a field of cancerization. *Cancer Res.* 60, 3893–3898.
- Patel, V., Senderowicz, A.M., Pinto, D., Jr., Igishi, T., Raffeld, M., Quintanilla-Martinez, L., Ensley, J.F., Sausville, E.A., and Gutkind, J.S. (1998). Flavopiridol, a novel cyclin-dependent kinase inhibitor, suppresses the growth of head and neck squamous cell carcinomas by inducing apoptosis. *J. Clin. Invest.* 102, 1674–1681.
- Patturajan, M., Nomoto, S., Sommer, M., Fomenkov, A., Hibi, K., Zangen, R., Poliak, N., Califano, J., Trink, B., Ratovitski, E., and Sidransky, D. (2002). DeltaNp63 induces beta-catenin nuclear accumulation and signaling. *Cancer Cell* 1, 369–379.
- Pignon, J.P., Bourhis, J., Domenge, C., and Designe, L. (2000). Chemotherapy added to locoregional treatment for head and neck squamous-cell carcinoma: three meta-analyses of updated individual data. MACH-NC Collaborative Group. Meta-Analysis of Chemotherapy on Head and Neck Cancer. *Lancet* 355, 949–955.
- Pomerantz, R.G., and Grandis, J.R. (2003). The role of epidermal growth factor receptor in head and neck squamous cell carcinoma. *Curr. Oncol. Rep.* 5, 140–146.
- Rosin, M.P., Cheng, X., Poh, C., Lam, W.L., Huang, Y., Lovas, J., Berean, K., Epstein, J.B., Priddy, R., Le, N.D., and Zhang, L. (2000). Use of allelic loss to predict malignant risk for low-grade oral epithelial dysplasia. *Clin. Cancer Res.* 6, 357–362.
- Salomon, D.S., Brandt, R., Ciardiello, F., and Normanno, N. (1995). Epidermal growth factor-related peptides and their receptors in human malignancies. *Crit. Rev. Oncol. Hematol.* 19, 183–232.
- Shin, D.M., Mao, L., Papadimitrakopoulou, V.M., Clayman, G., El-Naggar, A., Shin, H.J., Lee, J.J., Lee, J.S., Gillenwater, A., Myers, J., et al. (2000). Biochemopreventive therapy for patients with premalignant lesions of the head and neck and p53 gene expression. *J. Natl. Cancer Inst.* 92, 69–73.
- Shin, D.M., Khuri, F.R., Murphy, B., Garden, A.S., Clayman, G., Francisco, M., Liu, D., Glisson, B.S., Ginsberg, L., Papadimitrakopoulou, V., et al. (2001). Combined interferon- α , 13-cis-retinoic acid, and alpha-tocopherol in locally advanced head and neck squamous cell carcinoma: novel bioadjuvant phase II trial. *J. Clin. Oncol.* 19, 3010–3017.
- Slaughter, D.P., Southwick, H.W., and Smejkal, W. (1953). Field cancerization in oral stratified squamous epithelium: Clinical implications of multicentric origin. *Cancer* 6, 963–968.
- Soulieres, D., Senzer, N.N., Vokes, E.E., Hidalgo, M., Agarwala, S.S., and Siu, L.L. (2004). Multicenter phase II study of erlotinib, an oral epidermal growth factor receptor tyrosine kinase inhibitor, in patients with recurrent or metastatic squamous cell cancer of the head and neck. *J. Clin. Oncol.* 22, 77–85.
- Sudbo, J., Kildal, W., Risberg, B., Koppang, H.S., Danielsen, H.E., and Reith, A. (2001). DNA content as a prognostic marker in patients with oral leukoplakia. *N. Engl. J. Med.* 344, 1270–1278.
- Sudbo, J., Lippman, S.M., Lee, J.J., Mao, L., Kildal, W., Sudbo, A., Sagen, S., Bryne, M., El-Naggar, A., Risberg, B., et al. (2004). The influence of resection and aneuploidy on mortality in oral leukoplakia. *N. Engl. J. Med.* 350, 1404–1413.
- van Zandwijk, N., Dalesio, O., Pastorino, U., de Vries, N., and van Tinteren, H. (2000). EUROSCAN, a randomized trial of vitamin A and N-acetylcysteine in patients with head and neck cancer or lung cancer. For the European Organization for Research and Treatment of Cancer Head and Neck and Lung Cancer Cooperative Groups. *J. Natl. Cancer Inst.* 92, 977–986.
- Vokes, E.E., Weichselbaum, R.R., Lippman, S.M., and Hong, W.K. (1993). Head and neck cancer. *N. Engl. J. Med.* 328, 184–194.
- Vokes, E.E., Kies, M.S., Haraf, D.J., Stenson, K., List, M., Humerickhouse, R., Dolan, M.E., Pelzer, H., Sulzen, L., Witt, M.E., et al. (2000). Concomitant chemoradiotherapy as primary therapy for locoregionally advanced head and neck cancer. *J. Clin. Oncol.* 18, 1652–1661.